FIG. 1

FIG. 2



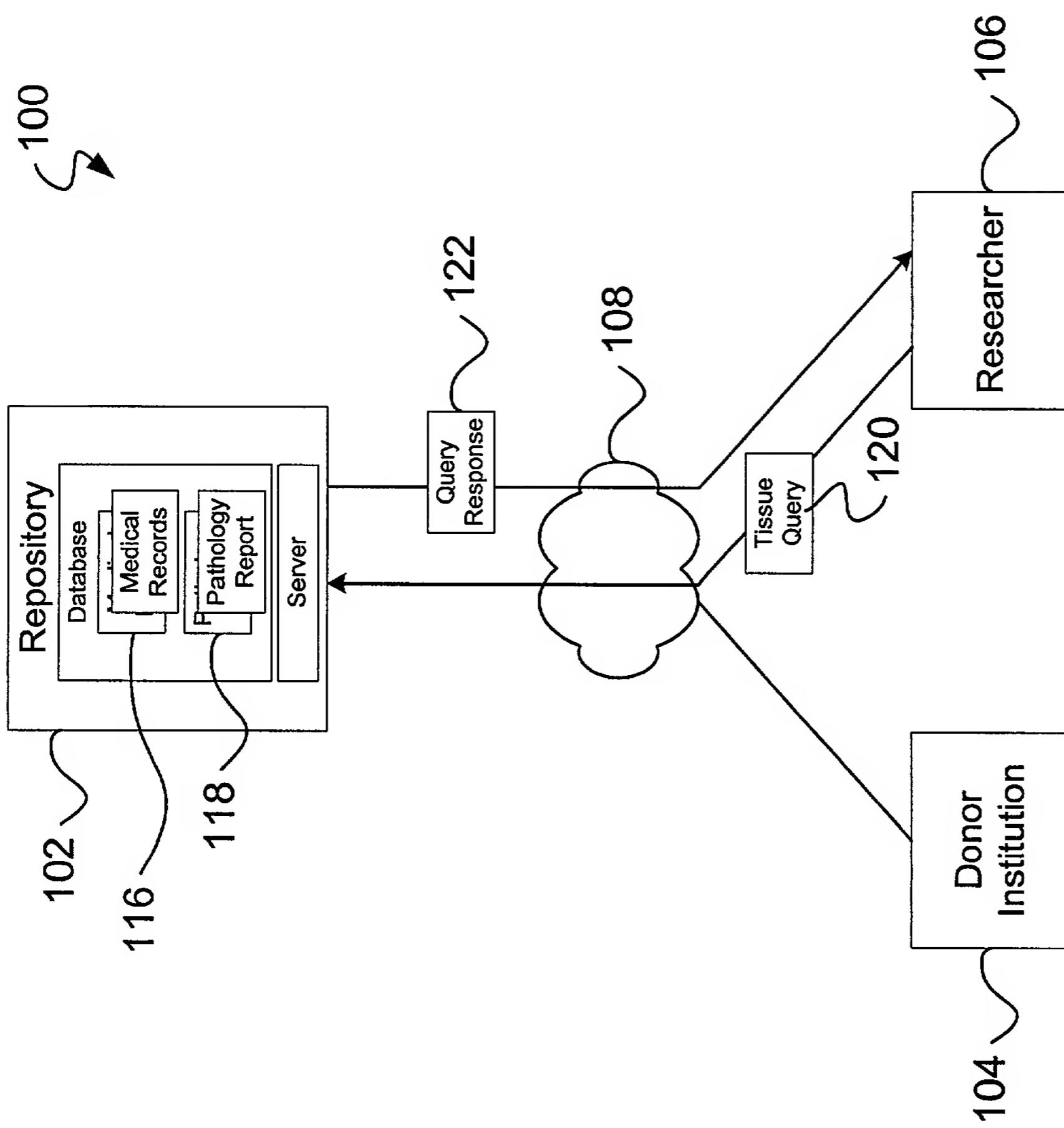

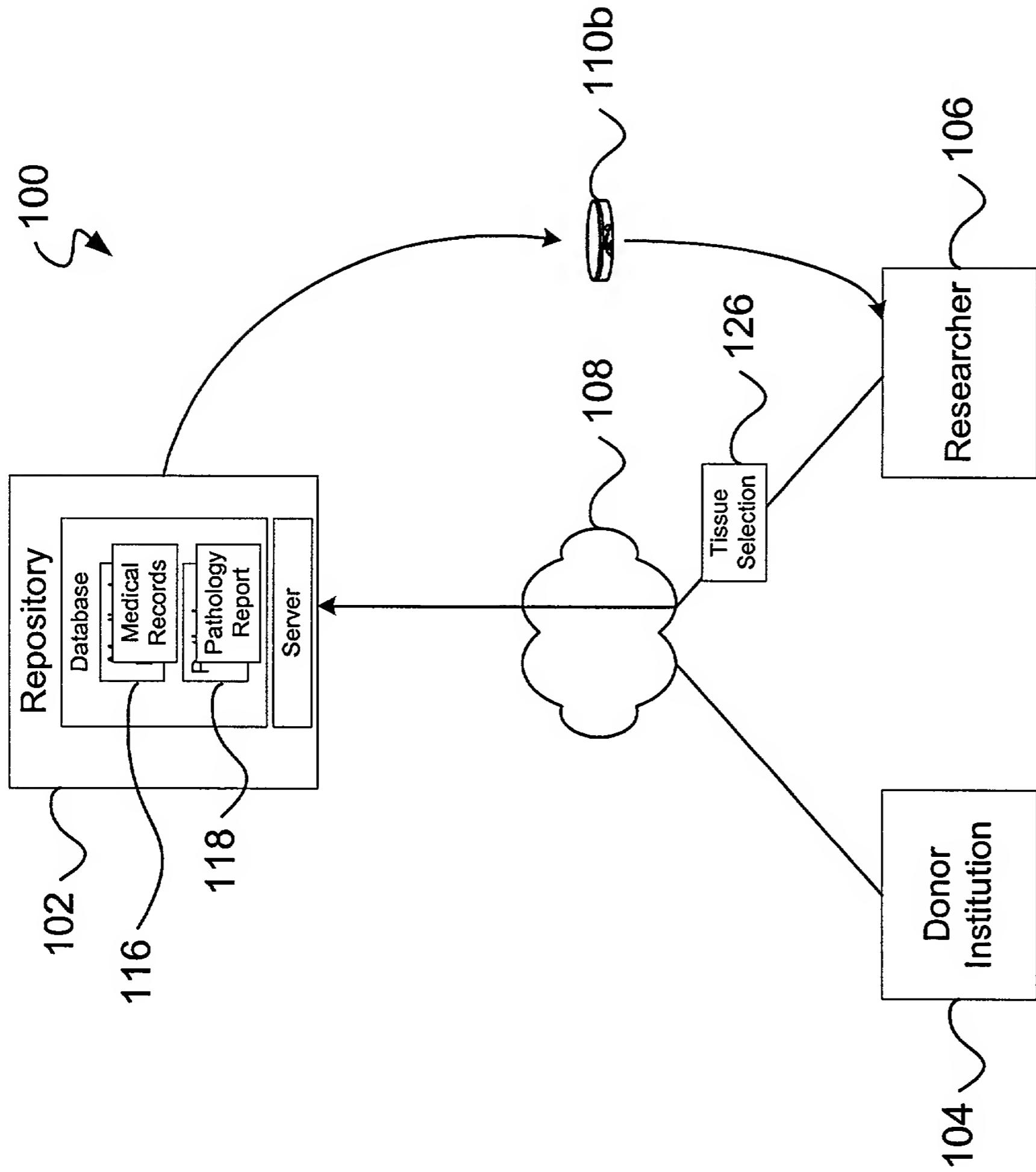

FIG. 3

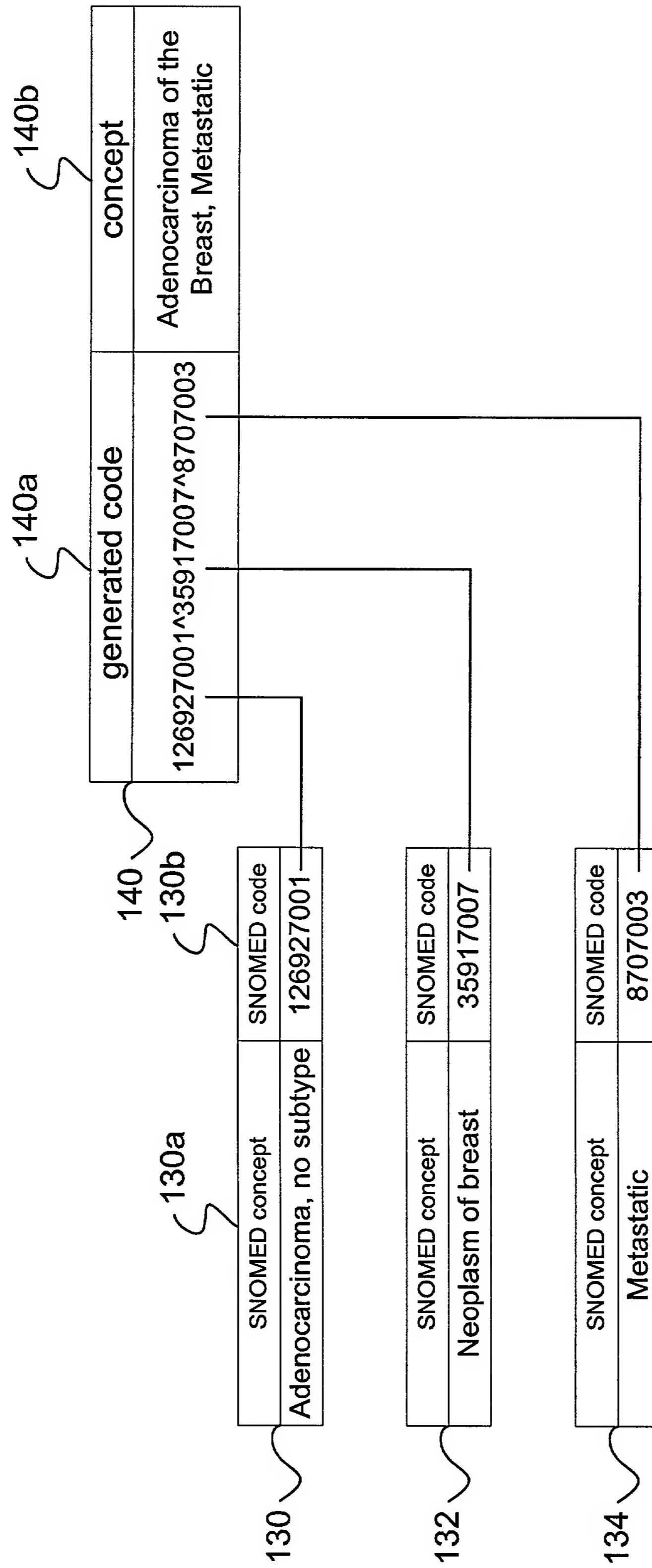

FIG. 4

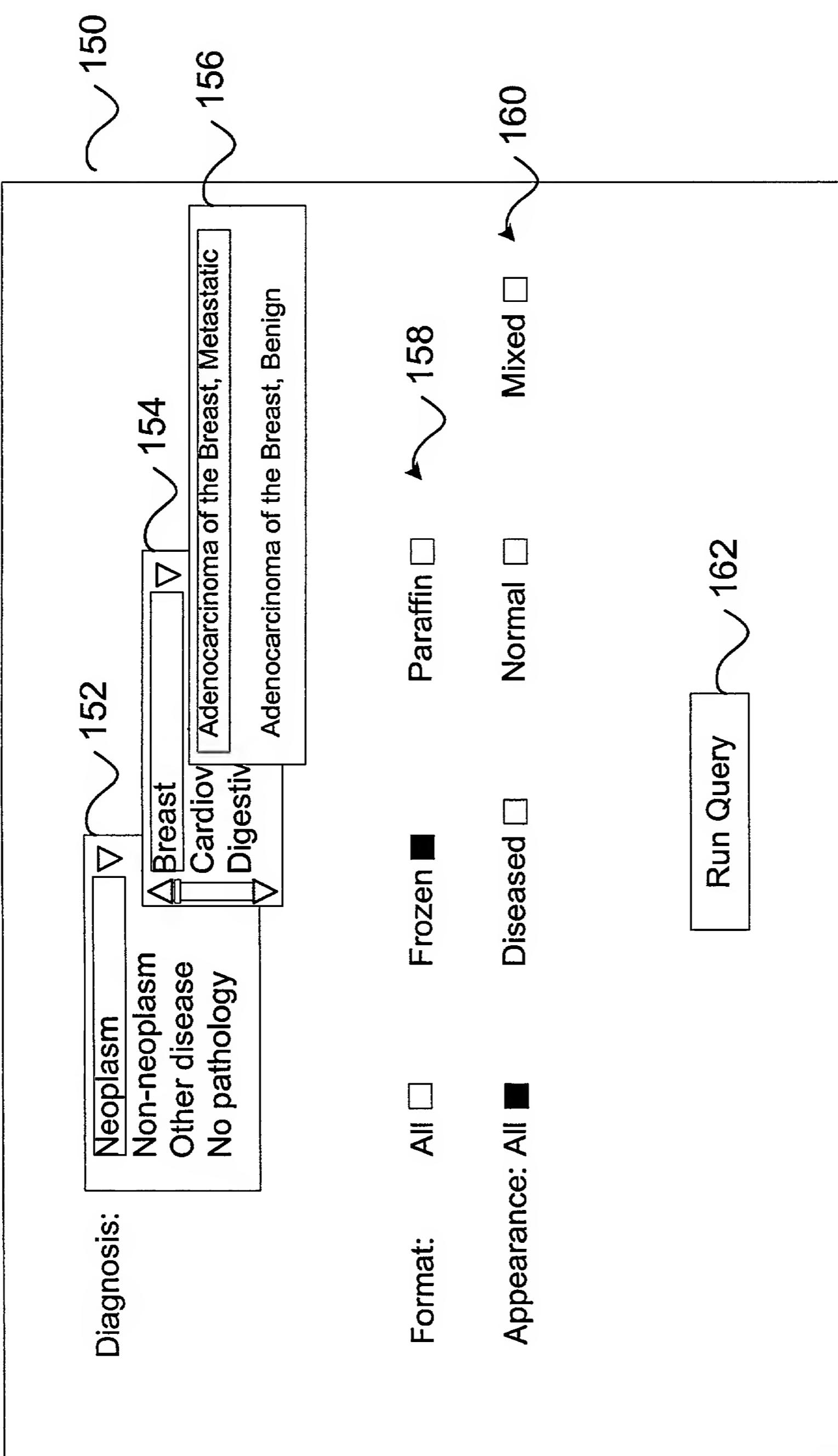

FIG. 5

Arda's ID: A10000008998	
Arda's Donor Specimen Pathology	
Case ID*	C10000008998
Pathology Report Date*	09 - 2001
Procedure*	Gastrectomy, sub
Other Procedure	N/A
Pathology Diagnosis	Select Diagnosis
Other Diagnosis	N/A
Tissue*	Select Tissue
Other Tissue	N/A
Tissue Size (cm x cm x cm)	<input type="text"/> X <input type="text"/> X <input type="text"/> Not Specified <input type="checkbox"/>
Tissue Weight (gm)	<input type="text"/> Not Specified <input type="checkbox"/>
Histological Type	Select Type <input type="button" value="▼"/>
Histological Nuclear Grade	Select Grade <input type="button" value="▼"/>

Adenocarcinoma of stomach

Adenocarcinoma of stomach, intestinal type

Adenocarcinoma of stomach, metastatic

Adenocarcinoma of stomach, signet ring cell type

Adenocarcinoma, metastatic, consistent with colon primary

Adenocarcinoma, metastatic, consistent with rectal primary

Adenocarcinoma, metastatic, consistent with gastric primary

Adenoma of cecum

Adenoma of cecum, tubular

Adenoma of colon

Adenoma of colon, tubular

Adenoma of colon, villous

Adenoma of liver

Adenoma of pancreas, microcystic

Adenoma of parotid gland, pleomorphic, cellular

FIG. 6

FIG. 7

